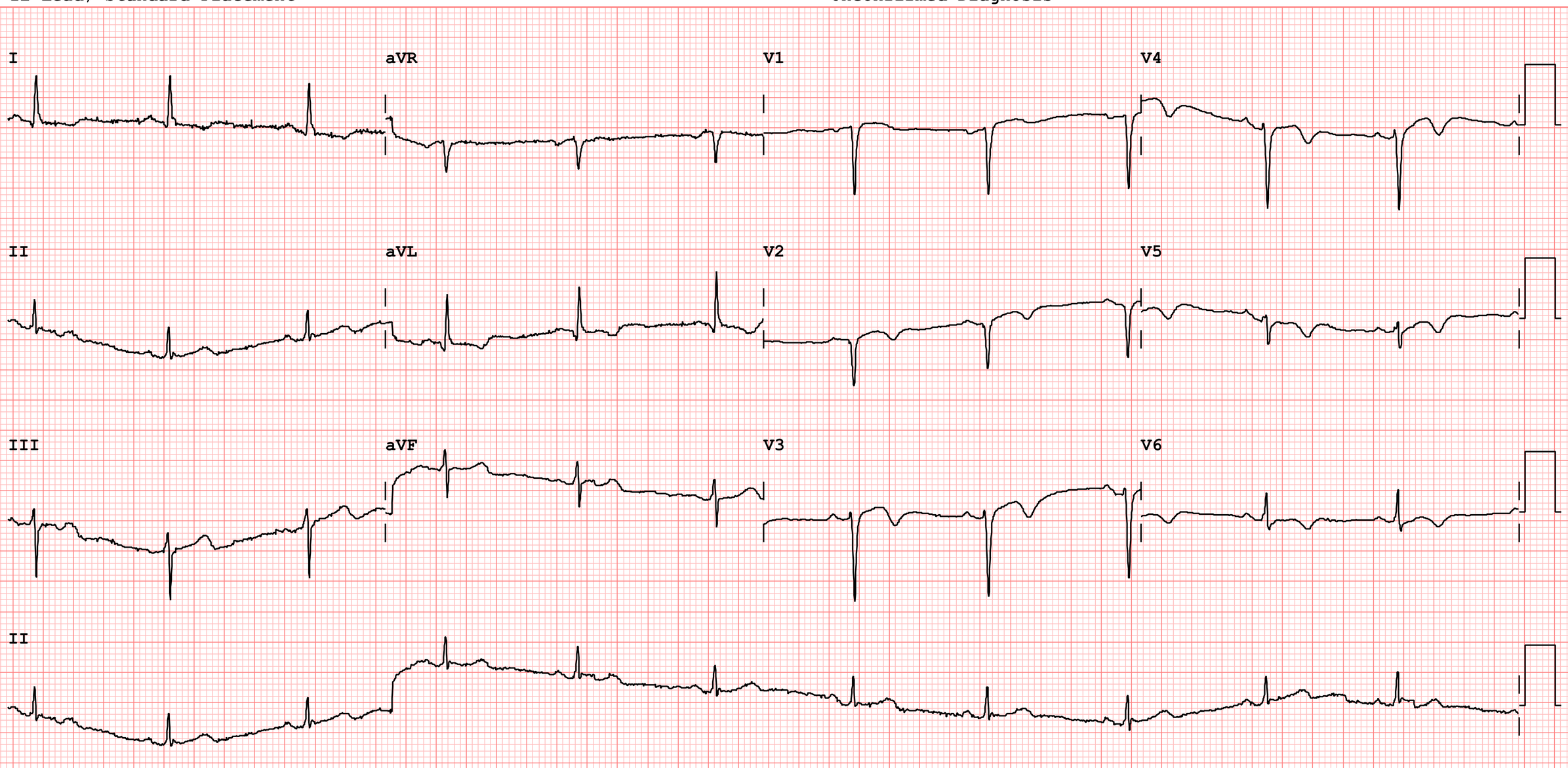
THOUTAM VIJENDAR 10/06/2022 17:55:37

57 Years Male SRINIVASA HEART CENTRE,HNK,WGL.

Rate	67	. SINUS RHYTHM.....normal P axis, V-rate 50- 99
RR	896	. ANTEROSEPTAL INFARCT, AGE INDETERMINATE.....Q >35mS, T neg, V1-V2
PR	139	. LATERAL LEADS ARE ALSO INVOLVED.....lat Q or ST-T abnormalities
QRSD	93	. BASELINE WANDER IN LEAD(S) II,III,aVF,V4
QT	392	
QTcB	414	
QTcF	407	
--AXIS--		
P	-11	
QRS	14	
T	113	

- ABNORMAL ECG -

12 Lead; Standard Placement Unconfirmed Diagnosis



Device: Speed: 25 mm/sec Limb: 10 mm/mV Chest: 10.0 mm/mV F 60~ 0.15-150 Hz 100B CL P?